This study material was created to innovate the subject of Surgery and orthopedics of large animals, with grant support from IVA 2024 VETUNI as part of the project 2024FVL/1670/16.

Coffin joint

- dorsolateral approach

Volume of local anesthetics: 4-6 ml

Limb in weight-bearing position.

Injection technique:

Insert the needle 1 cm above the coronary band and 2,5 cm lateral or medial from the midline of the foot.

The needle is inserted from a vertical position and directed distally and medially to the midline at 45 ° angle.

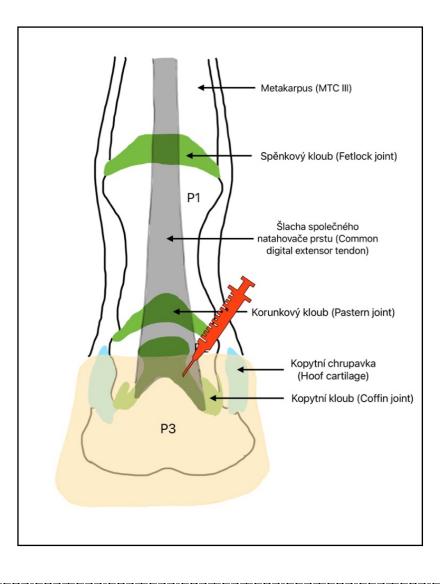





This study material was created to innovate the subject of Surgery and orthopedics of large animals, with grant support from IVA 2024 VETUNI as part of the project 2024FVL/1670/16.

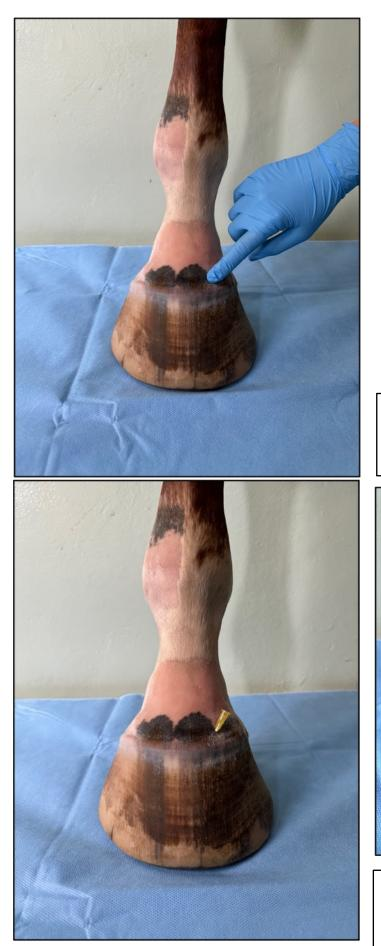

The injection site is 1 cm above the coronary band, 2 cm lateral or medial from the midline of the foot.

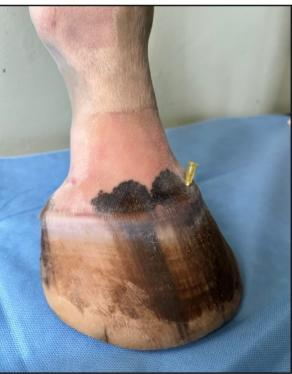

Insert the needle distally and medially to the midline of the foot at 45 ° angle.



IVA 2024 – Equine regional anesthesia and joint injection

