This study material was created to innovate the subject of Surgery and orthopedics of large animals, with grant support from IVA 2024 VETUNI as part of the project 2024FVL/1670/16.

## Pastern joint

## - palmar/plantar approach

Volume of local anesthetics: 8-10 ml at each site.

Limb in a flexed position.

## Injection technique:

The needle is inserted perpendicular to the limb into the Vdepression, the needle is directed along the palmar/plantar aspect of the bone.

The V-depression is formed by the palmar aspect of firt phalanx dorsally, the distal eminence of firt phalanx distally and the lateral brach of the superficial digital flexor tendon.

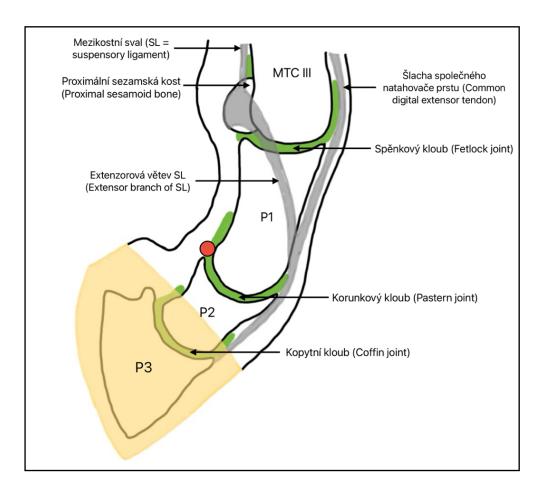



IVA 2024 – Equine regional anesthesia and joint injection



This study material was created to innovate the subject of Surgery and orthopedics of large animals, with grant support from IVA 2024 VETUNI as part of the project 2024FVL/1670/16.

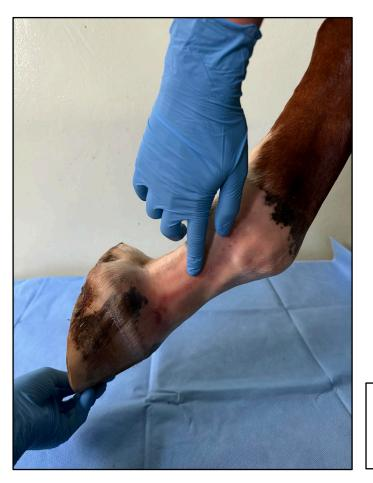

The injection site is at the palmar/plantar aspect of the bone, where is the V-depression formed.

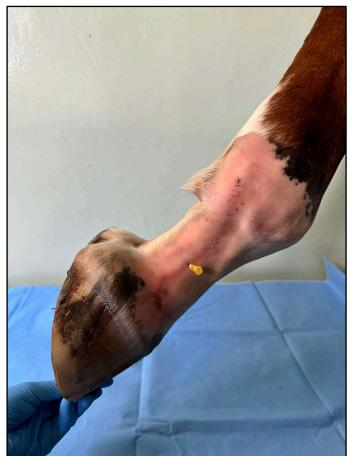

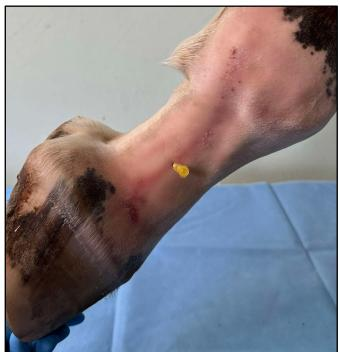

The needle is directed along the palmar/plantar aspect of the bone.



IVA 2024 – Equine regional anesthesia and joint injection

