Fetlock joint

- distal approach

Volume of local anesthetics: 8-12 ml at each site.

Limb in weight-bearing position.

Injection technique:

The distal approach is performed in the palpable depression by the distal aspect of the proximal sesamoid bone. The borders of the injection site are the distal aspect of the proximal sesamoid bone and colateral sesamoidean ligament proximally.

The needle is inserted in the depression and directed slightly dorsally and proximally until the joint is entered.

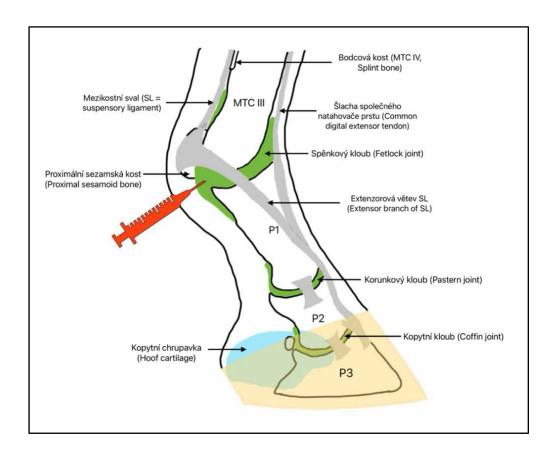





This study material was created to innovate the subject of Surgery and orthopedics of large animals, with grant support from IVA 2024 VETUNI as part of the project 2024FVL/1670/16.

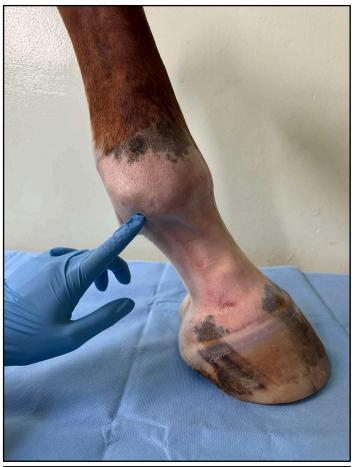

The injection site is bordered by the distal aspect of the proximal sesamoid bone and colateral sesamoidean ligament proximally.

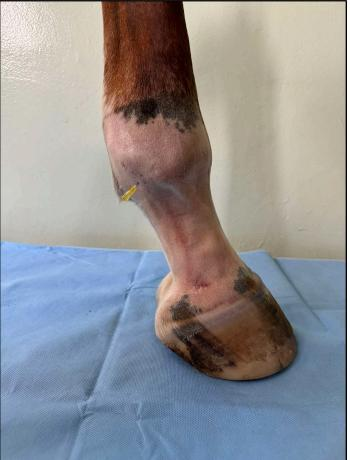

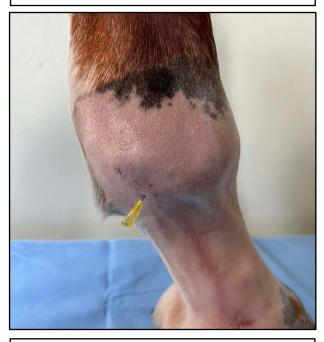

The needle is inserted in the depression and directed slightly dorsally and proximally until the joint is entered.



