This study material was created to innovate the subject of Surgery and orthopedics of large animals, with grant support from IVA 2024 VETUNI as part of the project 2024FVL/1670/16.

Fetlock joint

- palmar/plantar approach

Volume of local anesthetics: 8-12 ml at each site.

Limb in a flexed position.

Injection technique:

The needle is inserted into the lateral aspect of the palmar/plantar pouches of the fetlock join. The border consist of the distal ends of the third metacarpal/matatarsal bone proximally, proximal sesamoid bone distally, the third metacarpal/metatarsal bone dorsally, the lateral branch of the suspensory ligament.

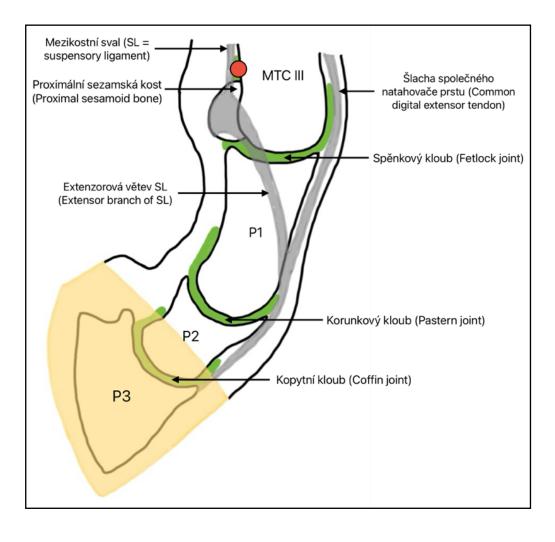



IVA 2024 – Equine regional anesthesia and joint injection



This study material was created to innovate the subject of Surgery and orthopedics of large animals, with grant support from IVA 2024 VETUNI as part of the project 2024FVL/1670/16.

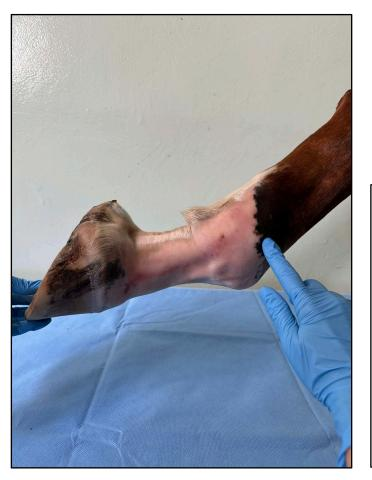

The injection site is between the distal ends of the third metacarpal/matatarsal bone proximal proximally, sesamoid distally, third bone the metacarpal/metatarsal bone dorsally, the lateral branch of the suspensory ligament.

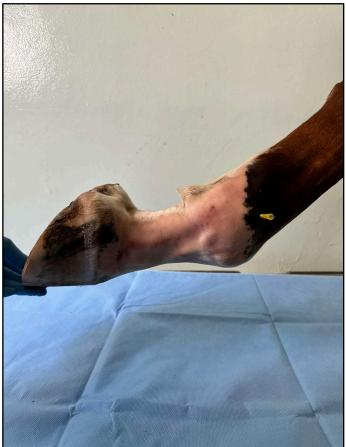

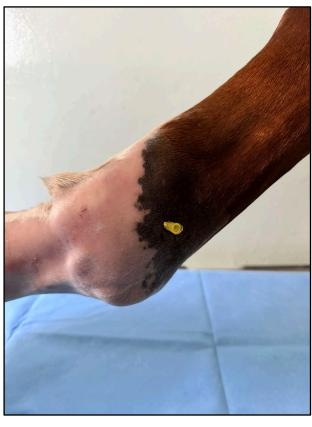

The needle in place.



IVA 2024 – Equine regional anesthesia and joint injection

